QUESTION 7

BAL, what is your diagnosis?



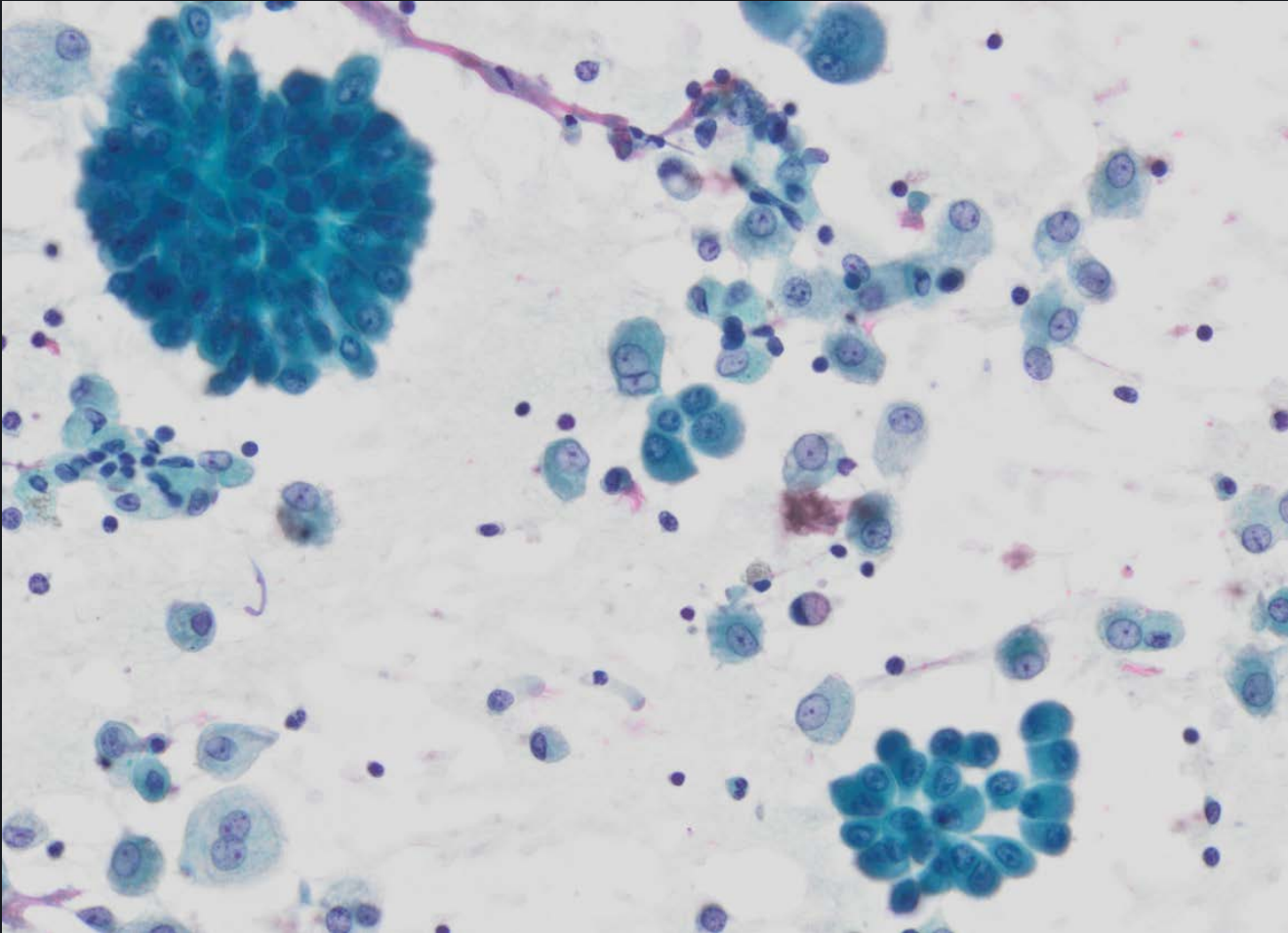

A reactive type II pneumocytes

B Cells of an adenocarcinoma

C Mesothelioma cells

QUESTION 8

Mediastinal lymph node. What is the diagnosis?



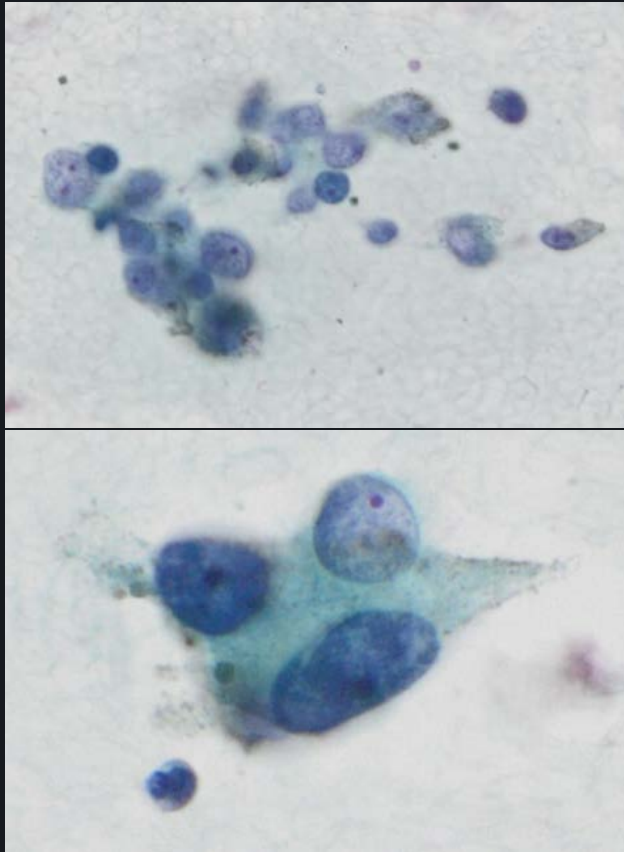

- ☒ A manifestation of SCLC
- ☐ B manifestation of malignant melanoma
- ☐ C No signs for malignancy

RESOLUTION

SOX-10 ICC



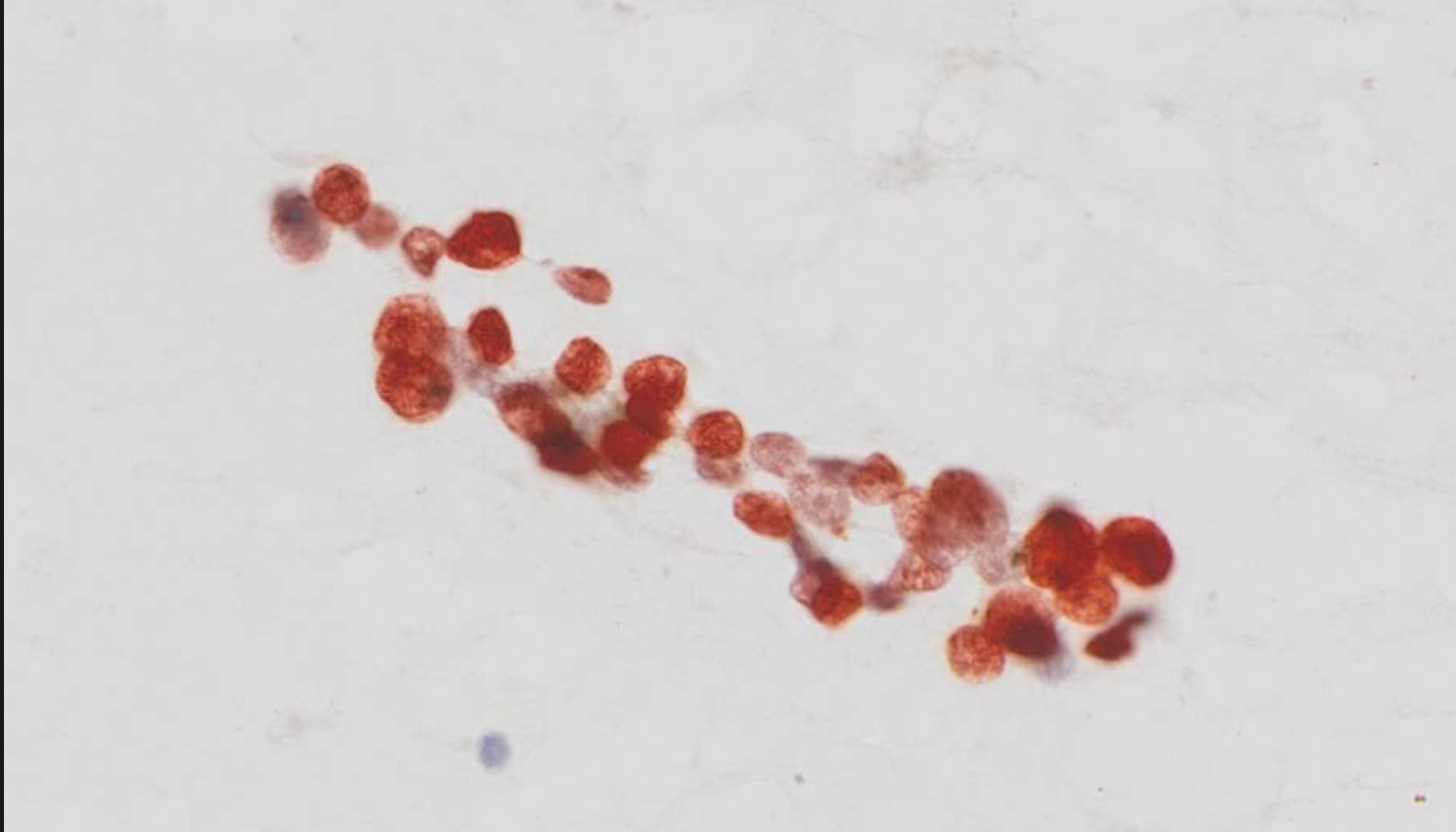

QUESTION 9

«Knacknuss» – a hard nut to crack: chronic pericardial effusion, older woman – fifty-fifty chance

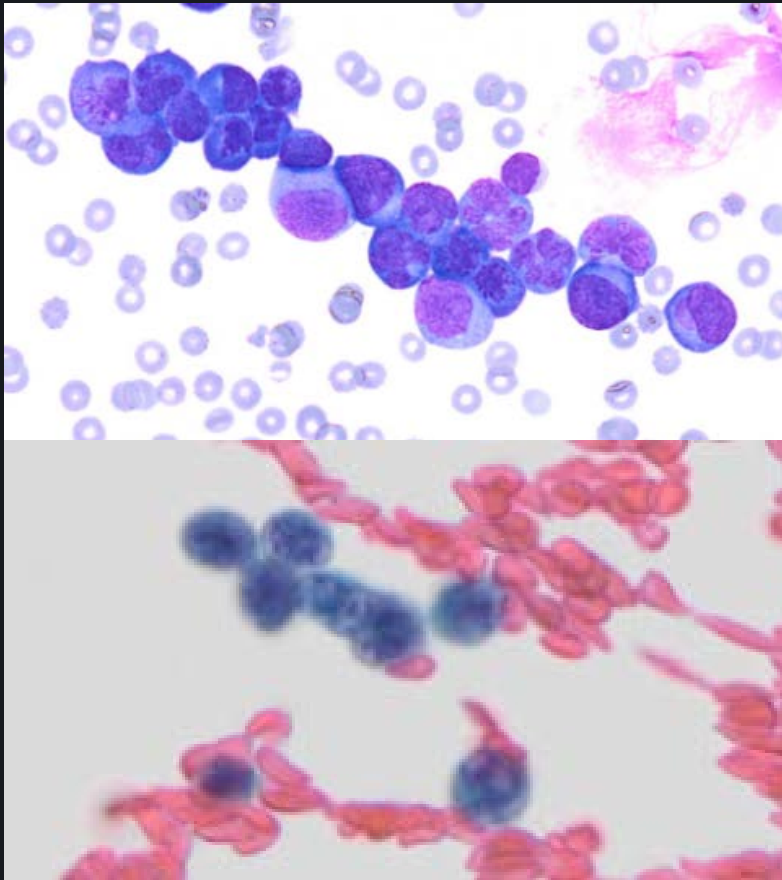

A Atypical Myeloid cells

B Carcinoma cells

QUESTION 10

Which antibody provided a clear diagnosis?



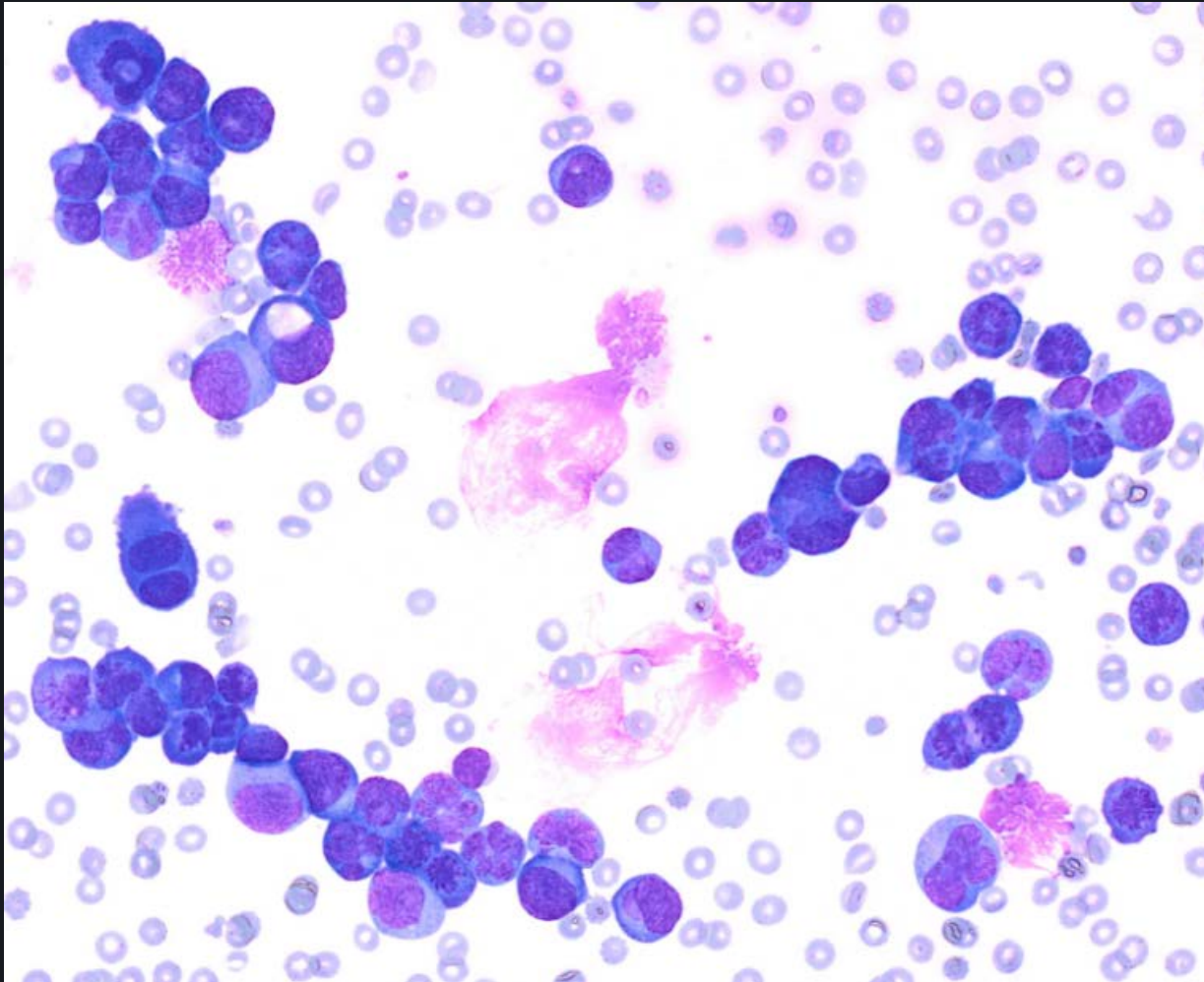

A NTRK

B SMARCA4

C NUT